

Int Poster J Dent Oral Med 2003, Vol 5 No 01, Poster 168

## Immediate Bridge Restored Implants Under Functional Loading

- A Study in Mini-Pigs -

**Language:** English

**Authors:** Jörg Neugebauer<sup>1</sup>, U. Thams<sup>2</sup>, F. San Roman<sup>2</sup>, H. Steveling<sup>3</sup>, J. E. Zöller<sup>1</sup>

<sup>1</sup>Medical Center University to Cologne Clinic and Teaching Hospital for Dental Surgery and for Oral-, Maxillo and Plastic Facial Surgery, Germany

<sup>2</sup>University Complutens Madrid, Spain

<sup>3</sup>University Heidelberg, Germany

**Date/Event/Venue:**

March 14-16, 2002

17th Annual Meeting Academy of Osseointegration

Dallas/Texas

Poster Award

1st Prize for Best Poster

### Introduction

The immediate loading of dental implants in partially edentulous patients has not been widely investigated. Following the experience of the treatment of the anterior mandible (Ledermann 1979, Ledermann 1988), immediate loading requires pre-conditions such as immobilization of the implants with a superstructure and shortened surgical and prosthetic treatments (Brunski 1993). The preparation of the receptor site in the mandible is accomplished with drills. In soft bone, improvement of the bone quality can be achieved by BoneCondensing (Fürst 1999). This technique can also be used to perform minor sinus-lift procedures. Adaptation of the receptor site by "under-sizing" the osteotomy relatively to the implant is another option to help achieve primary stability (Schmidinger 1999). An animal study on mini pigs was performed to evaluate the clinical success and bone reaction during the course of osseointegration for implants in the mandible and maxilla.

### Material and Methods

The premolars and the first molar were removed. After three months, implant placement and prosthetic temporization was performed for 61 XiVE® implants (FRIADENT GmbH, Mannheim, Germany). 27 implants were placed in the maxilla and 34 in the mandible. The preparation in the mandible was performed with drills. The preparation in the maxilla was performed by BoneCondensing technique to increase the local bone quantity and quality with an internal sinus-lift. The special thread design with a lower thread profile in the crestal portion allows a differentiated implant site preparation with the final crestal drill. Based on the bone quality, internal condensation by the implant is used to improve the final insertion torque. 49 implants were stabilized with prefabricated caps and glass fiber ribbons. The bridges were cemented onto the abutments at the end of surgery and controlled until the animals were sacrificed. Markers for the histological staining were given according to the protocol of Becker et al. (1992).

### Summary

Immediate loading of dental implants in the partially edentulous patient has not been investigated widely. Immediate loading requires immobilization of the implants by the superstructure (Ledermann, Brunski). An animal study was performed to evaluate the clinical success and the bone metabolism during the course of osseointegration on 12 implant borne bridges. Three months after tooth extraction implant insertion and prosthetic treatment was performed.

29 implants out of 62 had an insertion torque (IIT) above 35 Ncm. The average insertion torque of the implants per bridge (BIT) were determined. If the BIT was higher than 35 Ncm the bridges were successful after 4 months of loading. The histomorphometric finding of loaded and unloaded implants shows no significant difference. The procedure with prefabricated auxiliary parts allows fabricating a bridge reconstruction during one appointment as a predictable procedure if the parameters for success were considered.

### Clinical Procedure Step-by-Step



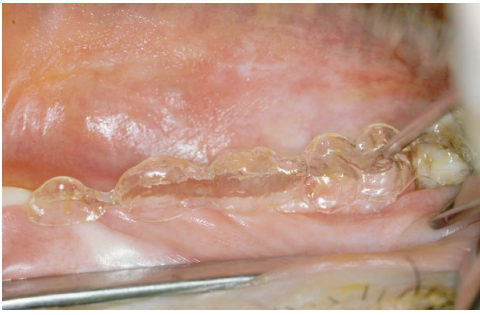

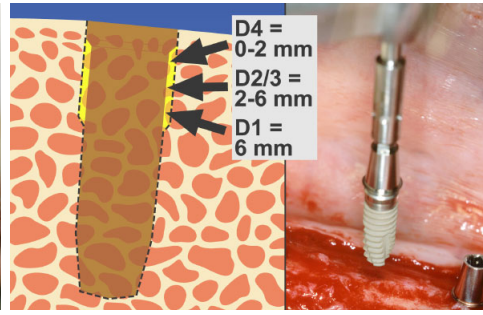

Prior to the extraction of the teeth an impression was made to fabricate a surgical stent for the implant placement and for the fabrication of the provisional bridge.

The implant sites were prepared with standard drills in the mandible. The depth of the crestal preparation was reduced in soft bone to create a tighter fit of the implant (internal condensation of the bone). The implants were placed with a hand piece at 15rpm.



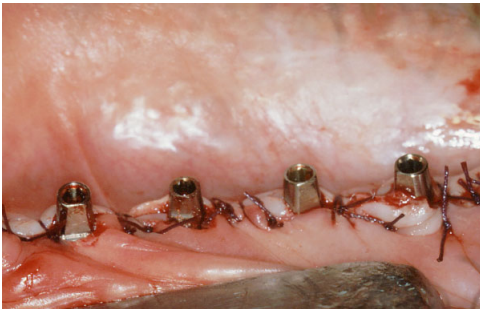

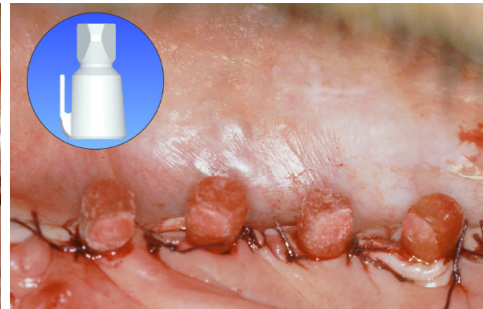

Situation after suturing: The implant mount called a TempBase stays in place as a temporary abutment. Complete wound closure was double checked to avoid contact of the temporary resin with the fresh wound.

The TempBases were resealed if the flats on the abutments were not placed in a straight line. The prefabricated TempBase caps were seated on the abutments for a stable reinforcement with fiber ribbon, a straight line is optimal.

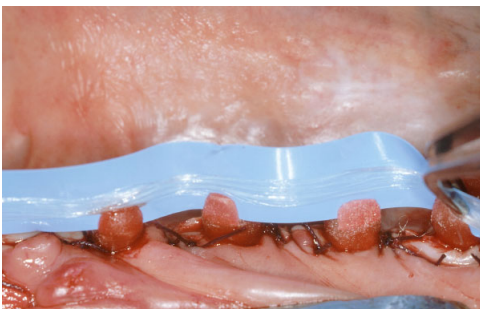

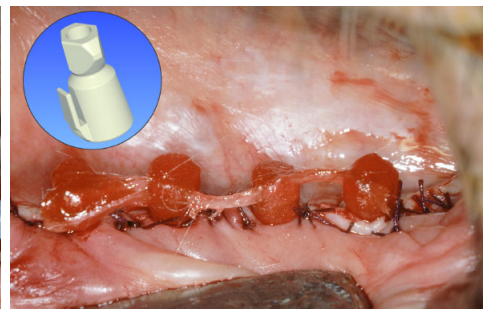

Light-cured fiber material was utilized to connect the caps. Contamination for the fibers with saliva or blood during the placement of the fiber core must be prevented.

Additional resin is applied to stabilize the fibers and increase the mechanical stability. The resin should be placed in thin layers to avoid tension in the superstructure during shrinkage of the material.

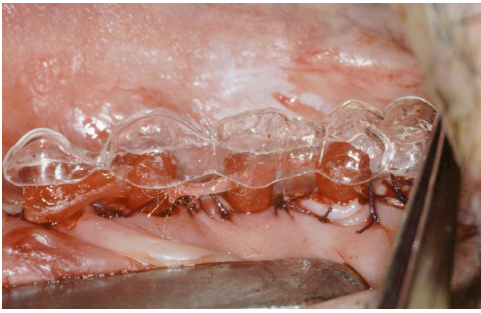

The template is double checked before the auto-polymerizing resin is applied. During polymerization, irrigation fluid is utilized to protect the soft tissue from the high temperature of the resin as it sets.

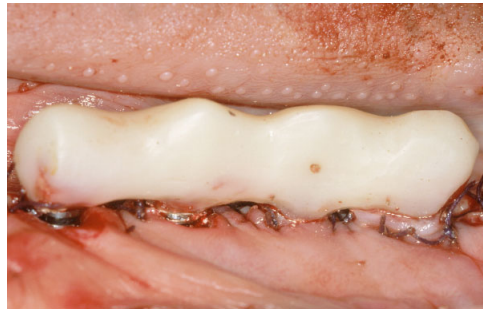

After final polymerization the superstructure is removed. Voids are filled-in with resin and the bridge is finished and polished. The bridge is cemented onto the TempBase abutments.

### Histological Findings



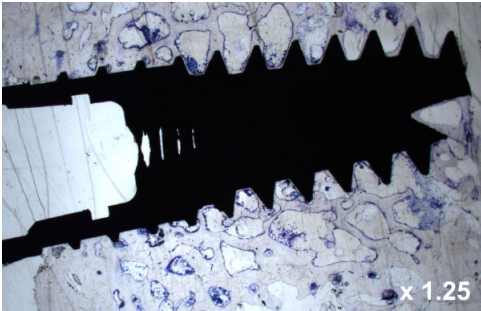

Toluidin blue staining of loaded implant. Good BIC, initial resorption until first rough surface.



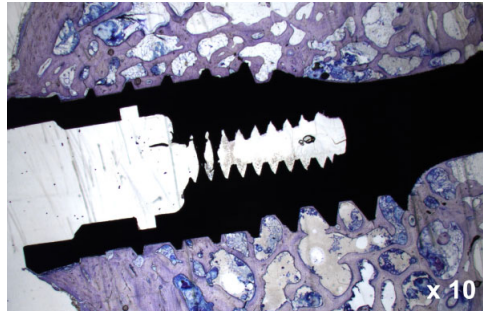

Toluidin blue staining of un-loaded implant. Complete BIC even at smooth collar of the implant.



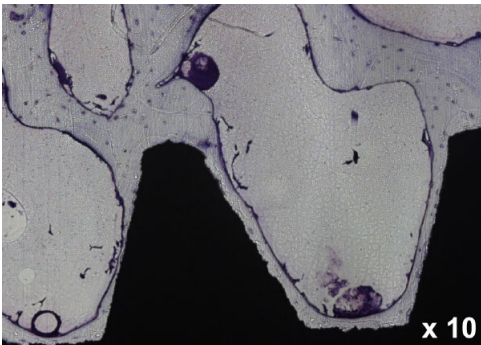

Toluidin blue staining of unloaded implant illustrates close bone-to-implant contact at the apical threads. The bone between the threads shows large marrow spaces.



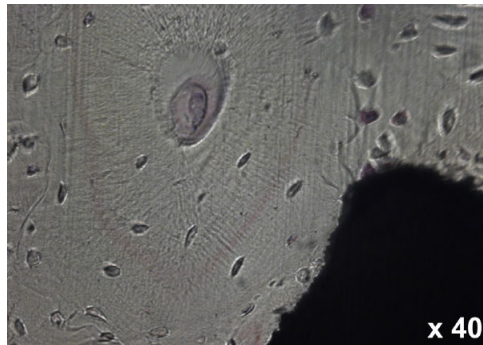

Toluidin blue staining of loaded implant with newly formed osteocyte between the apical threads. Alizarin staining shows time of reossification.



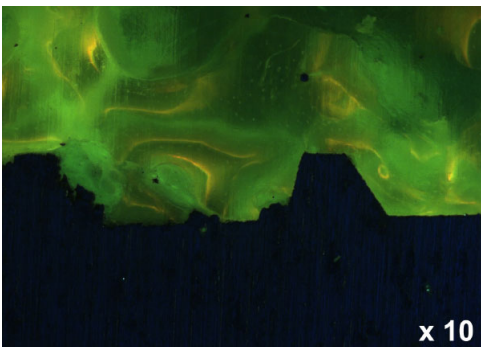

Unloaded implant in fluorescence microscopy shows active remodeling around the crestal threads after internal condensation.



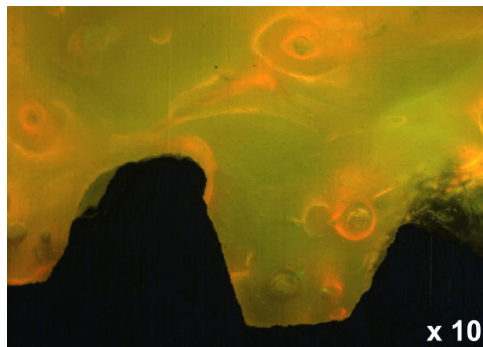

Fluorescence microscopy of the apical region of a loaded implant. Strongest cell activity is shown after eight weeks with Alizarin marker.



## Histomorphometric Analysis

	N	Mean value (%)	SD (%)	Minimum (%)	Maximum (%)
Bone-to-implant contact (immediately loaded)	28	77.8	5.9	66.8	83.5
Bone-to-implant contact (unloaded)	7	78.0			
p=0.917					
Interthread bone area (immediately loaded)	28	57.9	20.2	37.0	76.8
Interthread bone area (unloaded)	7	55.3			
p=0.735					
Peri-implant bone area (immediately loaded)	28	64.6	9.9	49.0	80.5
Peri-implant bone area (unloaded)	7	64.1			
p=0.735					

### Histomorphometric Analysis

The histomorphometric analysis was performed for the mandibular implants for statistical reasons. The following definitions were used:

**bone-to-implant contact** = length of the bone surface border in direct contact with the implant/complete implant surface.

**interthread bone density** = area of bone inside the threads/complete area inside the threads.

Surrounding the implant, up to a lateral extent of two mm **peri-implant bone density** = bone volume/tissue volume (McMillan et al. 2000).

A 2-way analysis of variance was used, with implant placement technique as first factor and animal identity as the second factor to compensate any influence by the study design (Kolmogorov-Smirnov-Test and Levene's Test). There was no significant difference (P-value  $\leq$  .05) for the bone to implant contact, the interthread and the peri-implant bone density for the loaded and unloaded implants detected.

## Results

Due to the adaptation of the receptor site preparation based on the bone quality, utilizing cortical drills in the mandible and bone condensing instruments in the maxilla, 92% of all implants were placed with an insertion torque (**IIT**) above 25 Ncm. The mean value of the insertion torque per bridge (**BIT**) was evaluated. If the BIT was less than 35 Ncm the bridges were not stable and the implants were lost after a few weeks prior to the first recall. In the mandible, of the directly loaded implants (N=27) two failures occurred (92.6% success). The control implants in the mandible had a 100% success rate (N=7).

Three out of 22 directly loaded implants in the maxilla were stable after three months (13.6% rate). Two out of 5 control implants in the maxilla were stable (40% success rate).

<b>IIT / BIT</b>	<b>Maxilla</b>	<b>Mandible</b>
15 - 20 Ncm	4 (4) implants	-
25 - 30 Ncm	15 (12) implants	5 (5) bridges 4 (0) implants
35 - 45 Ncm	3 (3) implants	1 (0) bridges - 2 (0) bridges
50 and over Ncm	3 (2) implants	23 (2) implants 4 (0) bridges

Torque analysis loaded implants (failures)

<b>RFA-Value</b>	Minimum	Median	Maximum	Mean	N
<b>Maxilla</b>	67	76	80	75.2	5
<b>Mandible</b>	42	77	88	75.4	34

RFA-Analysis

There was no difference between loaded and unloaded implants regarding the RFA Resonance Frequency Analysis - values visible after three months of implant placement (Rasmusson 1998).

## Discussion

Primary stability is a pre-condition for immediate implant placement. Internal condensation has been used to improve primary stability. In the maxilla additional bone condensing was used to gain additional length into the sinus. With these techniques, BIT values between 25 and 45 Ncm were reached in the maxilla.

In the mandible the BIT values were between 35 Ncm and more than 50 Ncm.

Bridges with a BIT below 35 Ncm failed. Bridges with BIT above 35 Ncm were successful in the animal model. The control implants were placed next to the immediate loaded implants, losing the immediate loaded implants also damaged these implant sockets. The control implants in the mandible showed complete osseointegration. Histological observation and histomorphometric analysis showed no difference in bone contact for loaded and unloaded implants in successfully osseointegrated implants.

RFA-analysis showed no difference between mandible and maxilla. Also, there was no visible difference between loaded and unloaded implants.

The reduction of the occlusal contacts in the maxilla, to avoid maximal load was much more difficult than in the mandible due to the anatomy of the animal model.

In general this procedure, utilizing pre-fabricated components, allows the fabrication of a provisional bridge in one appointment for immediate loading. The histomorphometric evaluation demonstrates that immediate loaded implants shows no difference to unloaded implants four month after implant placement if the primary stability of the bridge was suitable for initial loading.

### Positive parameters

- **BIT** greater than 35 Ncm
- Implant stabilization by resin superstructure

### Negative parameters

- **BIT** less than 30 Ncm
- Internal sinus lift for gaining vertical bone height
- Limited reduction of horizontal load during the first weeks of initial loading

### Literature

- Becker, J. Meissner, T. Neukam, F.W. Knöfler, W. Graf, H.-L. / Reichart, P.: Tierexperimentelle Untersuchungen zur Einheilung von ANOF-beschichteten Titanimplantaten, 1991
- Brunski JB. Avoid pitfalls overloading and micromotions of intraosseous implants (interview). Dent Implantol Update, 1993; 4(10):77-81
- Fürst, U., Klug, D., Neugebauer, J.: Sinusbodenelevation mit dem FRIALIT-2 BoneCondenser, ZWR, 1999; 108: 506-510
- Ledermann P.D.: Die neue Ledermann-Schraube Quintessenz 1988, 5, 1-17
- Ledermann PD. Stegprothetische Versorgung des zahnlosen Unterkiefers mit Hilfe von plasma-beschichteten Titanschraubenimplantaten. Dtsch. Zahnärztl. Z. 1979; 34:907-911.
- Rasmusson, L., Meredith, N., Kahnberg, K.-E., Sennerby, L.: Stability assessments and histology of titanium implants placed simultaneously with autogenous onlay in the rabbit tibia, Int. J. Oral Maxillofac. Surg. 1998;27: 229-235
- Schmidinger, S., Uhl, F.: Sinus Elevation, is there a need for spezial implants? Posterpresentation EAO- Annual Meeting Copenhagen April 16-17,1999
- McMillan PJ, Riggs ML, Bogle GC, Crigger M. Variables that influence the relationship between osseointegration and bone adjacent to an implant. Int J Oral Maxillofac Implants 2000;15:654-661

*This Poster was submitted by Dr. Jörg Neugebauer.*

### Correspondence address:

*Dr. Jörg Neugebauer*

Medical Center University to Cologne  
Clinic and Teaching Hospital for Dental Surgery and  
for Oral-, Maxillo and Plastic Facial Surgery  
Kerpener Strasse 32  
D-50937 Cologne  
Germany

# Immediate Bridge Restored Implants Under Functional Loading - A Study in Mini-Pigs

Neugebauer J.<sup>1</sup>, Thams U.<sup>2</sup>, San Roman F.<sup>1</sup>, Staveling H.<sup>3</sup>, Zöller J. E.<sup>1</sup>

<sup>1</sup>University Göttingen, Germany  
<sup>2</sup>University Würzburg, Germany  
<sup>3</sup>University Heidelberg, Germany



## Introduction

The immediate loading of dental implants in partially edentulous patients has not been widely investigated. Following the experience of the treatment of the anterior maxilla (Ludemann 1970, Ludemann 1990), immediate loading requires pre-conditions such as immobilization of the implants with a superstructure and shortened surgical and prosthetic treatment (Bross 1963). The preparation of the receptor site in the maxilla is accompanied with drills, in soft bone, improvement of the bone quality can

be achieved by BoneConditioning (Frost 1966). This technique can also be used to perform instant atraumatic procedures. Adaptation of the receptor site by "underloading" the osteotomy relative to the implant is another option to help achieve primary stability (Schnedinger 1995). An animal study on mini pigs was performed to evaluate the clinical success and bone reaction during the course of osteointegration for implants in the maxilla and mandible.

## Material and Methods

The prosthesis and the final molars were removed. After three months, implant placement and prosthetic preparation was performed for 12 IMPL implants (FRAZANT GmbH, Mannheim, Germany). 27 implants were placed in the maxilla and 36 in the mandible. The preparation in the maxilla was performed by BoneConditioning technique to increase the local bone quality and quality with an implant screw. The special thread design with a

lower thread profile in the crestal portion above the final crestal drill. Based on the bone quality, instant condensation by the implant is used to improve the final insertion torque. 49 implants were replaced with perforated steel and glass fiber ribbons. The bridges were cemented into the sockets at the end of surgery and controlled until the animals were sacrificed. Methods for the histological staining were given according to the protocol of Becker et al. (1982).

## Summary

Immediate loading of dental implants in the partially edentulous patient has not been investigated widely. Immediate loading requires immobilization of the implants by the superstructure (Ludemann 1970). An animal study was performed to evaluate the clinical success and the bone reaction during the course of osteointegration on 12 implant bone bridges. Three months after tooth extraction, implant insertion and prosthetic treatment was performed. 26 implants out of 52 had an insertion torque

(IT) above 35 Nm. The average insertion torque of the implants per bridge (ITB) was determined. If the ITB was higher than 35 Nm the bridges were successful after 4 months of loading. The histomorphometric finding of loaded and unloaded implants shows no significant difference. The procedure with prefabricated auxiliary part allows fabricating a bridge reconstruction during one appointment as a preclinical procedure if the parameters for success were considered.

## Literature

Bross I. (1963) Immediate loading of dental implants. J Prosthet Dent 14: 1-10.  
 Ludemann J. (1970) Immediate loading of dental implants. J Prosthet Dent 23: 1-10.  
 Ludemann J. (1990) Immediate loading of dental implants. J Prosthet Dent 63: 1-10.  
 Schnedinger H. (1995) Immediate loading of dental implants. J Prosthet Dent 74: 1-10.  
 Becker J. et al. (1982) Histomorphometric evaluation of dental implants. J Prosthet Dent 67: 1-10.

## Clinical Procedure Step-by-Step



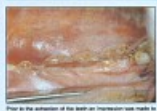

Photo of the preparation of the receptor site in the maxilla. The special thread design with a lower thread profile in the crestal portion above the final crestal drill.



The implant site was prepared with atraumatic procedures. The special thread design with a lower thread profile in the crestal portion above the final crestal drill.



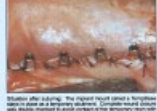

Preparation of the receptor site in the mandible. The special thread design with a lower thread profile in the crestal portion above the final crestal drill.



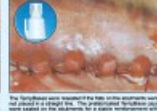

The implant site was prepared with atraumatic procedures. The special thread design with a lower thread profile in the crestal portion above the final crestal drill.



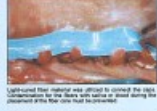

Preparation of the receptor site in the maxilla. The special thread design with a lower thread profile in the crestal portion above the final crestal drill.



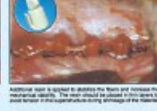

The implant site was prepared with atraumatic procedures. The special thread design with a lower thread profile in the crestal portion above the final crestal drill.



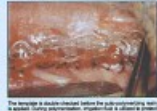

Preparation of the receptor site in the mandible. The special thread design with a lower thread profile in the crestal portion above the final crestal drill.



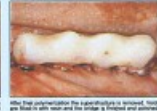

The implant site was prepared with atraumatic procedures. The special thread design with a lower thread profile in the crestal portion above the final crestal drill.

## Histological Findings



Maxilla: Bone reaction around the implant. The special thread design with a lower thread profile in the crestal portion above the final crestal drill.



Mandible: Bone reaction around the implant. The special thread design with a lower thread profile in the crestal portion above the final crestal drill.



Maxilla: Bone reaction around the implant. The special thread design with a lower thread profile in the crestal portion above the final crestal drill.



Mandible: Bone reaction around the implant. The special thread design with a lower thread profile in the crestal portion above the final crestal drill.



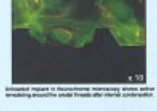

Maxilla: Bone reaction around the implant. The special thread design with a lower thread profile in the crestal portion above the final crestal drill.



Mandible: Bone reaction around the implant. The special thread design with a lower thread profile in the crestal portion above the final crestal drill.



Maxilla: Bone reaction around the implant. The special thread design with a lower thread profile in the crestal portion above the final crestal drill.



Mandible: Bone reaction around the implant. The special thread design with a lower thread profile in the crestal portion above the final crestal drill.

## Histomorphometric Analysis

Parameter	Maxilla	Mandible
Mean insertion torque (IT)	32.1	35.2
Mean insertion torque per bridge (ITB)	32.1	35.2
Mean bone density (BD)	1.2	1.5
Mean bone quality (BQ)	1.2	1.5
Mean bone volume (BV)	1.2	1.5
Mean bone mineral density (BMD)	1.2	1.5
Mean bone mineral content (BMC)	1.2	1.5
Mean bone mineral density (BMD)	1.2	1.5
Mean bone mineral content (BMC)	1.2	1.5

The histomorphometric analysis was performed for the maxilla and mandible for the immediate loaded implants. The following differences were noted:  
 - Maxilla: higher insertion torque and ITB compared to the mandible.  
 - Mandible: higher bone density and BQ compared to the maxilla.  
 - Both: no significant difference in BV and BMD.

## Results

Due to the adaptation of the receptor site preparation based on the bone quality, achieving optimal fits in the maxilla and bone condensing treatments in the mandible, 52% of all implants were placed with an insertion torque (IT) above 25 Nm. The mean value of the insertion torque per bridge (ITB) was evaluated. If the ITB was less than 35 Nm the bridges were not stable and the implants were lost after a few weeks

prior to the first recall. In the maxilla, of the directly loaded implants (M12) two failures occurred (16.6% failures). The control implants in the maxilla had a 100% success rate (M17). Three out of 22 directly loaded implants in the maxilla were stable after three months (13.6% rate). Two out of 9 control implants in the maxilla were stable (44% success rate).

### Torque analysis loaded implants (120min)

ITB (Nm)	Maxilla	Mandible
10-25 Nm	8 (16 implants)	-
26-35 Nm	13 (13 implants, 4 (13 implants)	4 (13 implants)
36-45 Nm	3 (3 implants, 1 (3 implants)	2 (3 implants)
46 and over Nm	3 (3 implants)	29 (3 implants, 4 (3 implants)

### RFA-Analysis

RFA-Value	Maxilla	Mandible	Maxilla	Mean	N
Maxilla	67	70	80	15.2	5
Mandible	42	77	65	15.4	34

There was no difference between loaded and unloaded implants regarding the RFA Resonance Frequency Analysis - values

### Results after three months of implant placement (Fitzmaurice 1998)

Parameter	Maxilla	Mandible
Mean insertion torque (IT)	32.1	35.2
Mean insertion torque per bridge (ITB)	32.1	35.2
Mean bone density (BD)	1.2	1.5
Mean bone quality (BQ)	1.2	1.5
Mean bone volume (BV)	1.2	1.5
Mean bone mineral density (BMD)	1.2	1.5
Mean bone mineral content (BMC)	1.2	1.5

## Discussion

Primary stability is a pre-condition for immediate implant placement. Instant condensation has been used to improve primary stability in the maxilla additional bone condensing was used to gain additional length into the bone. With these techniques, ITB values between 25 and 45 Nm were reached in the maxilla.

The reduction of the occlusal contacts in the maxilla, to avoid maximal load was much more difficult than in the mandible due to the anatomy of the animal model. In general, this procedure, using prefabricated components, allows the fabrication of a provisional bridge in one appointment for immediate loading. The histomorphometric analysis shows no difference to unloaded implants four months after implant placement. If the primary stability of the bridge was suitable for initial loading.

### Positive parameters

- ITB greater than 35 Nm
- Implant stabilization by vein superstructure

### Negative parameters

- ITB less than 35 Nm
- Internal stress on for gaining vertical bone height
- Limited reduction of horizontal load during the first weeks of initial loading