

Int Poster J Dent Oral Med 2002, Vol 4 No 4, Poster 149

International Poster Journal

## Lateral transmandibular approach to the skull base in children -A report of three cases

**IP** 

Language: English

Authors: Dr. Christian Küttner, Prof. Dr. Dr. Jarg-Erich Hausamen, Dr. Dr. Rupert Dempf, Dr. Dr. Peter Brachvogel Department of Oral & Maxillofacial Surgery, Hannover University Hospital, Germany (Prof. Dr. Dr. Hausamen)

#### Date/Event/Venue:

9.11.-10.11.2001 9th Meeting of the German Association of Scull Base Surgery Hannover/Germany

## Introduction

High demands have to be placed on surgical approaches for tumors of the cranial base, particularly with regard to pediatric operations. A good surgical view, a minimum possible impairment of facial skull growth, the prevention of tooth and dental pulp injuries and the preservation of motor and sensory nerve integrity should mainly be considered. From 1993 until 1996 three children aged between 8 months and 6 years with tumors of the cranial base underwent surgery in our clinic through a lateral transmandibular approach. The follow-up of two of those children could be observed right up until now.

## Surgical Technique

In all these patients preauricular incision with temporal and submandibular extention was performed (Fig. 1). After identification of glossopharyngeal nerve, vagus nerve, accessorius and hypoglossus nerve the internal carotis artery was followed up to the cranial base. The trunk of the facial nerve was prepared in the parotid gland up to the peripheral branch. From the preauricular incision the zygomatic arch was osteotomized temporarily, pedicled at the masseter muscle and placed caudally. The mandibula was prepared cranially on the lateral surface of the ascending ramus and could then be osteotomized above the mandibular foramen. The cranial segment was exarticulated at the skull base, leaving the discus articularis, pedicled at the temporal muscle and displaced cranially (Fig. 2-7). Now a wide access to the cranial base was provided and the tumors could be resected. The refixation of the ascending mandibular ramus as well as of the zygomatic arch was carried out according to the children's age using 2.0 mm mini- or microosteosynthetic plates.

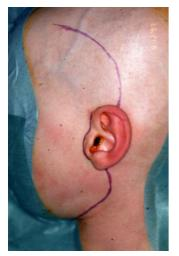

Fig. 1: Preauricular incision with temporal and mandibular extension.

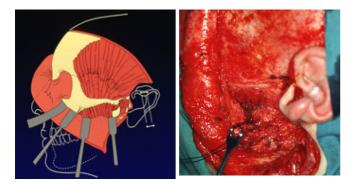

Fig. 2 and 3: After incision preauricular pretaration of the zygomatic  $\operatorname{arch}$ 

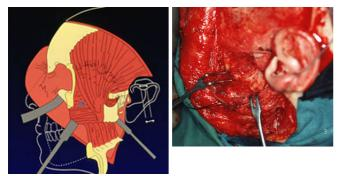

Fig. 4 and 5: Zygomatic arch was osteotomized temporarily, pedicled at the masseter muscle and placed caudally.

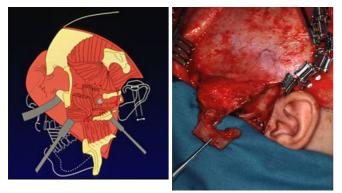

Fig. 6 and 7: The mandibula was prepared cranially on the lateral surface of the ascending ramus. After osteotomy of the mandibule above the foramen, the cranial segment was exarticulated at the skull base.

## Cases

The lateral transmandibular approach was performed in two children (Case 1 and 2) with a intracranial extended sarcoma and in another infant with a teratoma of the skull base (Case 3). In all cases the access to the tumors was sufficient for resection. The postoperative wound healing process was uneventful in all patients, the opening of the mouth was not impaired. The first patient (Case 1) died 7 months postoperatively of cerebral metastases. The other two children, by then 9 and 7 years old, have been free of recidives until now. However, a hypoplasia of the part of the face involved as well as a growth deficit in the ascending mandibular ramus, leading to an inclined occlusal plane, could be detected as the results of the treatment. In the now 7-year-old child (Case 3) was successfully treated with an external osteodistraction device because of mandibular retrognathie.

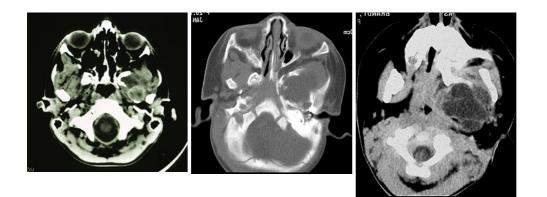

Fig. 8-10: Preoperative CTs of case 1 (Fig. 8) and case 2 (Fig. 9) presenting a sarcoma. Case 3 (Fig. 10) had a teratoma of the skull base.

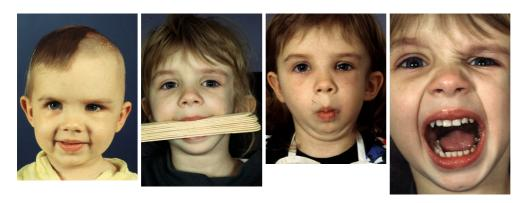

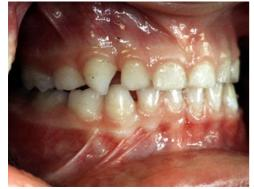

Fig. 11-15: A little girl, who underwent surgery because of a sarcoma, after resection of a sarcoma via transmandibular approach and during follow-up. Due to restricted opening of the mouth two years postoperatively, an ablation of the coronoid process had to be performed in the 9-year-old child. Today, this child has a normal range of opening the mouth as iwell as a normal dentition. The initial retrusion of the entire mandibula could be corrected favourably.

## Conclusion

Considering the severe diagnosis, the patients showed good results with acceptable deficits. As far as the tumor surgery is concerned, this approach has proved to be successful according to our experience and met all the requirements extensively. Growth impairment of the mandible can be corrected successfully by distraction osteogenesis technique.

## Literature

- 1. Attenborough, N. R.: Maxillectomie via a temporal approach. J Laryngol Otol 94, 149-162, 1980.
- 2. Denecke, H. J.: Der infratemporale Zugangsweg zur Orbita und zur fossa pterygoidea. Fortschr Kief und Gesichtschir Bd XIV, Thieme, Stuttgart, 241-242, 1970.
- 3. Guleke: Allgemeine und spezielle chirurgische Operationslehre, 2. Auflage, Band 2: Gehirn, Gehirnschädel, Wirbelsäule, Rückenmark. Springer, Berlin, 428 ff., 1950.
- Obwegeser, H. L.: Temporal approach to the TMJ, the orbit and the retromaxillary-infracranial region. Head and Neck Surgery, 7, 185-199, 1985.
- 5. Sisson, G. A.: Cancer of the maxillary sinus; clinical classification and management. Ann. Otol Rhinol Laryngol 72, 1050, 1963.

- Sollmann, W.-P.: Vermeidung von Kieferklemme, Facialisparese und kosmetischen Störungen durch modifizierten pterionalen Zugang zur Schädelbasis. Vortrag auf der 32. Jahrestagung der Deutschen Gesellschaft für plastische und Wiederherstellungschirurgie, Hamburg, Oktober 1994.
- 7. Zehm, S.: Der retromaxilläre Raum. Thieme, Stuttgart, 1970.

This poster was submitted by Dr. Christian Küttner.

#### **Correspondence address:**

*Dr. Christian Küttner* Medizinische Hochschule Hannover Mund-Kiefer-Gesichtschirurgie Carl-Neuberg-Str. 1 30625 Hannover

## **Poster Faksimile:**



# Lateral transmandibular approach to the skull base in children

A report of three cases KUETTNER C, DEMPF R, BRACHVOGEL P, HAUSAMEN JE

innover University Hospital, Germany

#### Introduction

High demands have to be placed on surgical approaches for tumors of the cranial base, particularly with regard to pediatric operations. A good surgical view, a minimum possible impairment of facial skull growith, the pre-vention of tooth and dental pulp injuries and the preservation of motor and sensory nerve integrity should mainly be considered. From 1993 until 1996 three children aged between 8 months and 6 years with tumors of the crani-al base underwent surgery in our clinic through a lateral transmandibular approach. The follow-up of two of those children could be observed right up until now.

#### Surgical Technique

In all these patients presuricular incision with temporal and submandibular extention was performed (Fig. 1). After identification of glossopharyngeal narve, vagus narve, accessorius and real-

sopharyngeal narve, vagus narve, accessorus and hypoglossus narve the internal carctis artery was followed up to the cranial base. The trunk of the facial narve was prepared in the parotid gland up to the peripheral branch. From the presuruluar incision the zygomatic arch was cateotomized temporarily, pediclad at the massater muscle and placed caudaly. The mandblau was prepared cannially on the lateral surface of the ascending ramus and



could then be distributed above the manufaution Fig. I Peannauter of forament. The cranial segment was exarticulated at whether and manufact extension, the skull base, leaving the discus articulars, pedicled at the temporal muscle and displaced cranially (Fig. 2-7). Now a

vide access to the cranial base was provided and the tumors could

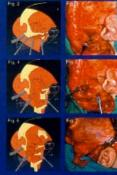

Zygenate arch was extentionated temporarily, perioded at the masseter mascle and placed raudally.

Fig. 6 and 7. The mandbula was prepared crans ally on the blocal surface of the ascending varias. After integers of the mandbule above the first men, the ofinial segment was easi finalized at the skull balls.

be resocted. The refixation of the ascending mandibular ramus a well as of the zygomatic arch was carried out according to the child ren's age using 2.0 mm mini- or microostecsynthetic plates.

#### Cases

The lateral transmandibular approach was performed in two children (Case 1 and 2) with a intracranial extended sarcoma and in another infant with a teratoma of the skull base (Case 3). In all cases the access to the tumors was sufficient for resection. The postoprative

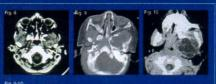

Properties CTs of case 3 (Fig.8) and case 2(Fig.9) presenting a surcarss. Case 3 (Fig.10) had a letatoma of the skull base.

wound healing process was uneveniful in all patients, the opening of the mouth was not impaired. The first patient (Case 1) died 7 months postoperatively of cerebral metastases. The other two children, by then 9 and 7 years old, have been free of recidives until now. However, a hypoptasia of the part of the face involved as well as a growth deficit in the ascending mandibular ramus, leading to an inclied occlusal plane, could be detected as the results of the treatment.





In of a second via transmandpulat appoarts and dilawap. Due to instruction opening of the mouth two obspensitively, an utilization of the common process that intermed in the System-old child. Today, the child has a range of opening the mouth as well as a mortal dealise initial influences of the entries mandbala could be conworked.

In the now 7-year-old child (Case 3) was successfully treated with an external osteodistraction device because of mandibular retrognathie.

#### Conclusion

Considering the severe diagnosis, the patients showed good results with acceptable deforts. As far as the tumor surgery is concerned, this approach has proved to be successful according to our experience and met all the re-quirements extensively. Growth impairment of the mandible can be corrected successfully by distraction osteogenesis technique.

#### Literature

[1] Aller Konsept. N. H. Manuschurther and Antonio Management. J Language: One 14, 143-142, 1380.

nergenia Famila Ketala Galanta - Bakin Tr Manata 2012/2011 (K.Gana

Honorest Springer Beren 428 \* 785

Aver of the markery once concernation and present of the second s

Juli Berlinstan Verlag of her Q. Jahrenberg Bestehan Gesettenhaft Friderichte und Weiter Bergehnungen Hertung Ostener 1914 (1) Jewei B.

La property to be a series of the series of

Education, W.P. Schedung, etc. Endpointments: Endpointment and Education particle II incompretation multiflatence administration. *Con-Col. Intelligence*, Verbag and Yor Schedungung.